

SIX-MONTH-OLD FOETUS SHOWING BONE DEVELOPMENT
Twentieth century



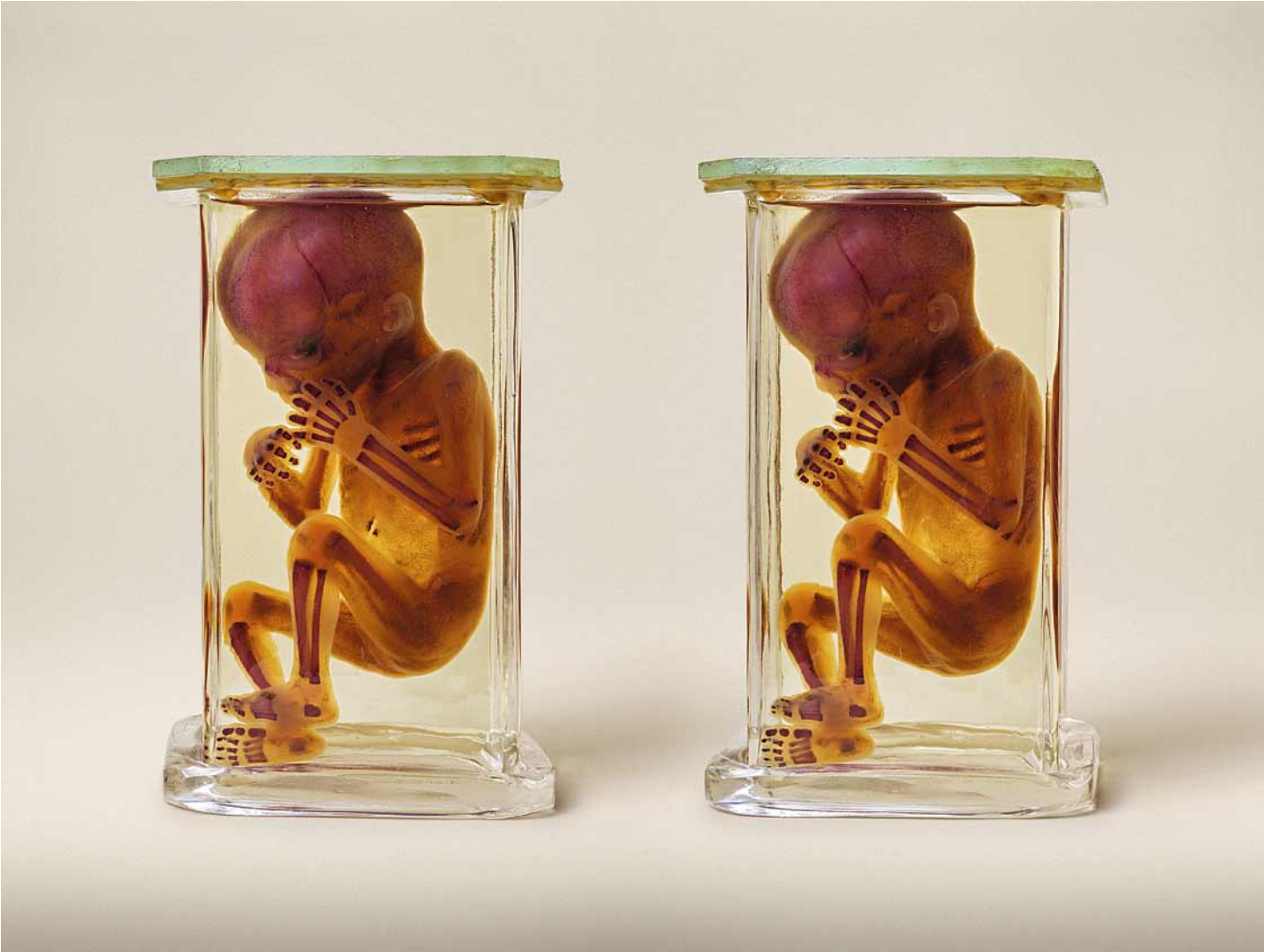

SKELETON OF A FOETUS WITH SIRENOMELIA
Before 1850



SIX-MONTH-OLD FOETUS IN UTERUS

1898



TRIPLETS

1937



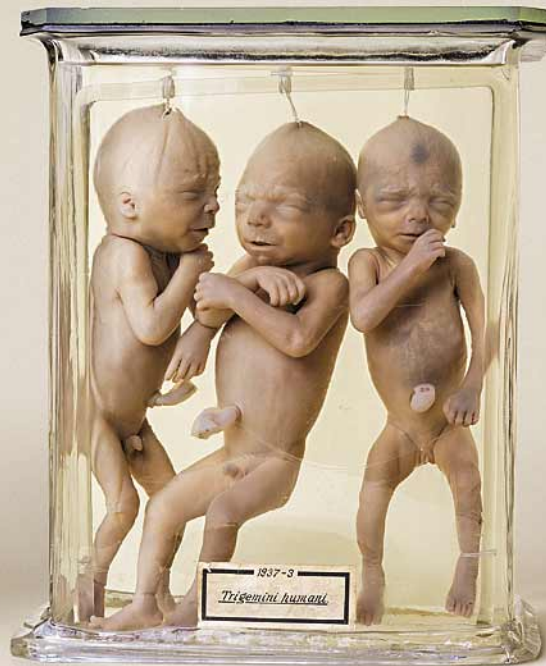

HEAD AND BRAIN OF AN EIGHT-MONTH-OLD FOETUS

1902



CONJOINED TWINS
Between 1850 and 1880



UNVERKÄUFLICHE LESEPROBE



Jim Naughten

Human Anatomy

Gebundenes Buch, Pappband, 136 Seiten, 27,0x22,0
50 farbige Abbildungen
ISBN: 978-3-7913-8329-3

Prestel

Erscheinungstermin: April 2017

 [Der Titel im Katalog](#)